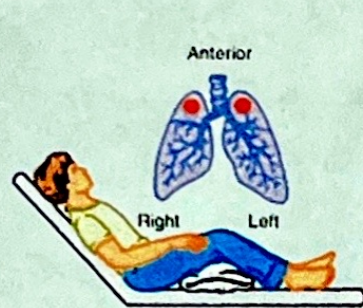
Anterior upper segment
(upper lobes)



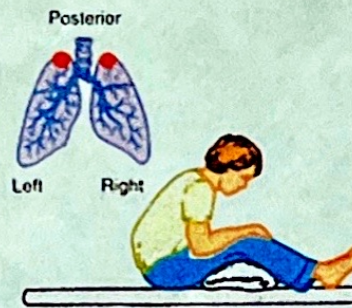

Posterior apical segment



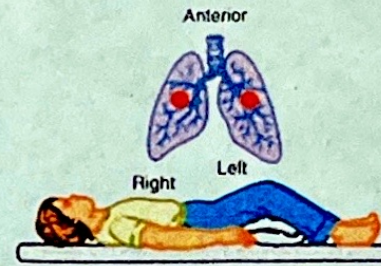

Anterior segments



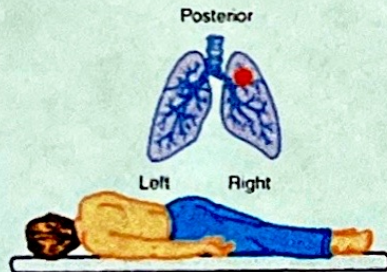

Right posterior segment



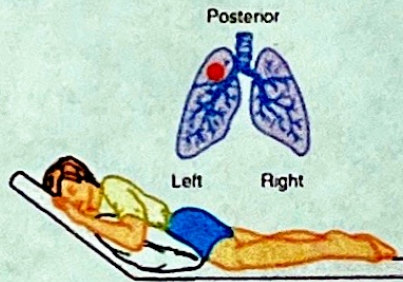

Left posterior segment



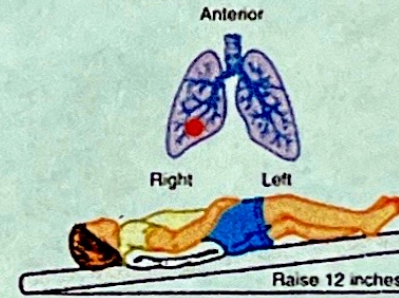

Right middle lobe



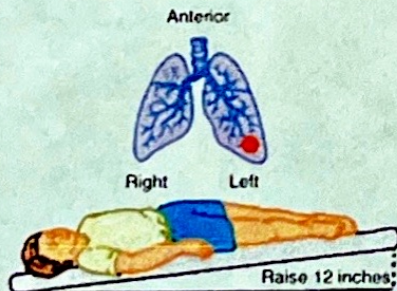

Left lingular



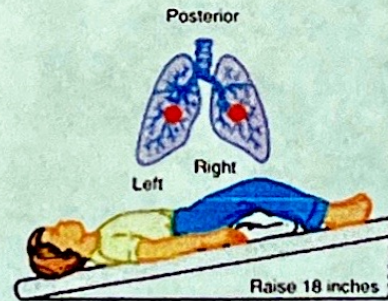

Anterior segments (lower lobes)



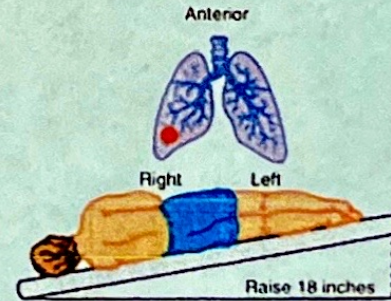

Right lateral segment



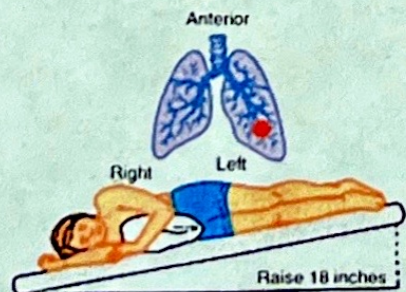

Left lateral segment



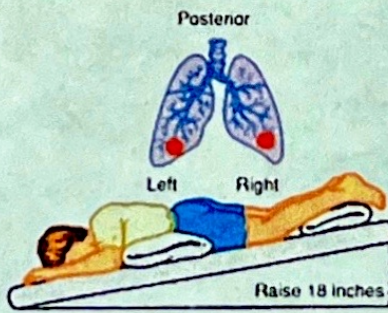

Posterior segments



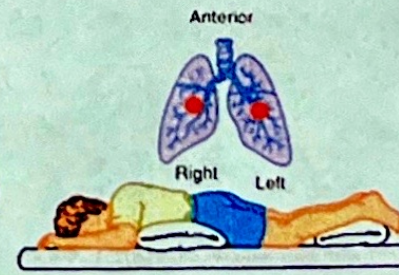

Superior segments